## Case Report

# Maxillary metastasis from carcinoma lung: An unusual presentation

#### **ABSTRACT**

Lung cancer is one of the most common cancers in the world affecting both men and woman. Common site of metastasis includes liver, adrenals, bone, and brain. Metastasis to the maxilla is very rare with only a few cases being reported so far. Here, we present a case of a 32-year-old male where metastatic lesion was discovered before primary tumor.

Keywords: Non-small cell lung cancer, metastasis, mediastinal lymph node

#### INTRODUCTION

Metastatic tumors in the oral cavity are rare and account for around 1% of all oral malignancies.<sup>[1,2]</sup> Common sources of metastasis to oral region are breast, lung, and kidney.<sup>[3]</sup> These lesions can mimic dental infections and can hinder speech and nutrition. The case presented here was first symptomatic with facial swelling and then was detected to have metastatic lung cancer.

In such rare presentations, the role of a biopsy is unprecedented. The immunohistochemical (IHC) markers done in the above case characterized the primary tumor and aided in further management of the patient.

#### **CASE REPORT**

A 32-year-old male reported to this hospital with swelling over his right cheek of 4-month duration. He did not have any known comorbidities and gave a history of tobacco chewing for the past 6 years (one or two pouches per day). On external examination, there was a diffuse swelling seen over the right maxilla, around 3 cm  $\times$  4 cm, from right commissure of mouth to 3 cm in front of right ear. Intraoral examination revealed well-defined solitary growth around 4 cm  $\times$  4 cm in the right maxillary gingiva buccal sulcus and alveolar region extending from mesial aspect of 14 to dental

Access this article online	
	Quick Response Code
Website:	
www.asjo.in	
200	5-10-6
DOI:	
10.4103/ASJO.ASJO_16_17	<b>国长数数数</b>

aspect of 17. It was firm in consistency and did not bleed on touch. History also revealed extraction of 16 followed by closure with buccally advanced flap, around 2 months ago. Contrast-enhanced computed tomography (CECT) of the face and neck was suggestive of a growth involving the upper gingiva buccal sulcus and the maxilla with bony destruction with no significant lymphadenopathy. Differential diagnosis of the swelling was carcinoma maxilla and cystic lesion of maxilla [Figure 1].

Tru-cut biopsy of the lesion revealed predominantly benign spindle cell proliferation with few islands of atypical epithelial cells with vague ductal/glandular formation [Figure 2]. The tumor cells were positive for thyroid transcription factor-1 and cytokeratin (CK) 7 and negative for cluster of differentiation 99, CK20, and vimentin, suggestive

### NIHARIKA BISHT, SANKALP SINGH, ARTI SARIN, DEEPAK MULAJKER<sup>1</sup>, SAMIR GUPTA<sup>2</sup>, PRABHA SHANKAR MISHRA<sup>3</sup>

Departments of Radiation Oncology, <sup>1</sup>Medical Oncology and <sup>2</sup>Surgical Oncology, Malignant Disease Treatment Centre, <sup>3</sup>Department of Pathology, Command Hospital (SC), Pune, Maharashtra, India

Address for correspondence: Dr. Niharika Bisht, Department of Radiation Oncology, Malignant Disease treatment Centre, Command Hospital (SC), Wanowrie, Pune, Maharashtra, India. E-mail: niharikabisht@gmail.com

This is an open access article distributed under the terms of the Creative Commons Attribution-NonCommercial-ShareAlike 3.0 License, which allows others to remix, tweak, and build upon the work non-commercially, as long as the author is credited and the new creations are licensed under the identical terms.

For reprints contact: reprints@medknow.com

**How to cite this article:** Bisht N, Singh S, Sarin A, Mulajker D, Gupta S, Mishra PS. Maxillary metastasis from carcinoma lung: An unusual presentation. Asian J Oncol 2017;3:136-8.

of metastatic adenocarcinoma with most likely a lung primary [Figure 3]. The IHC was negative for anaplastic lymphoma kinase and epidermal growth factor receptor mutation analysis.

With this diagnosis, the patient underwent a CECT scan of the chest, abdomen, and pelvis. It revealed a well-defined heterogeneously enhancing mass in posterobasal segment of left lower lobe around  $5.2~\rm cm \times 3.9~\rm cm \times 7.5~\rm cm$  in size with mild pleural effusion of left side. Multiple heterogeneously enhancing mediastinal lymph nodes were seen with bilateral nodular opacities in both the lung fields. There were multiple ill-defined poorly delineated space-occupying lesions involving all segments of the liver. The impression was that of a lung primary with multiple liver metastasis and multiple lung nodules bilateral lungs [Figures 4 and 5]. However, an endobronchial biopsy from the lesion was inconclusive.

In view of an imaging suggestive of a metastatic lung cancer with biopsy from maxilla confirming metastatic

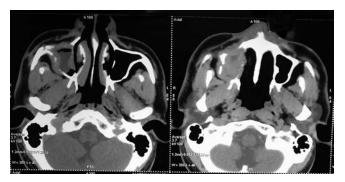

Figure 1: Axial images of contrast-enhanced computed tomography of face showing soft-tissue lesion in right maxilla with bony destruction

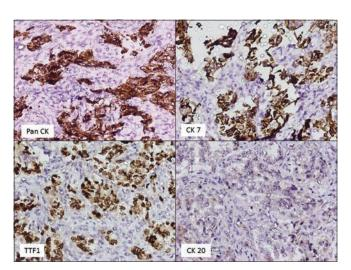

Figure 3: Tumor cells positive for thyroid transcription factor-1 and cytokeratin 7 and negative for cluster of differentiation 99, cytokeratin 20, and vimentin

adenocarcinoma, the patient was given a diagnosis of metastatic lung cancer. He was started on palliative chemotherapy with Pemetrexed and Carboplatin (4 cycles) and was treated with palliative radiotherapy (30 Gy/10#) to the maxillary swelling. He showed partial response to radiotherapy and is presently planned for further chemotherapy.

#### DISCUSSION

Metastasis to the maxilla from primary lung cancer is rare with only a handful of cases being reported so far. Hirshberg *et al.* reviewed 673 cases of oral metastasis, out of which 112 cases were metastasized from the lung, of which 58 were noted in the jawbones and 54 in the oral mucosa.<sup>[4]</sup> Age ranged from 47 to 84 years (median of 59 years) with slight predisposition toward the male gender.<sup>[5]</sup> It has been

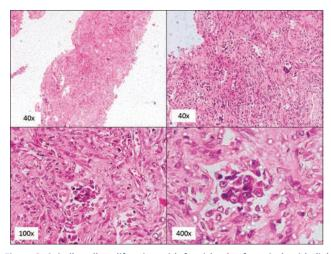

Figure 2: Spindle cell proliferation with few islands of atypical epithelial cells with ductal/glandular formation

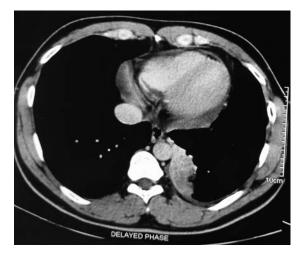

Figure 4: Well-defined heterogeneously enhancing mass in posterobasal segment of left lower lobe around 5.2 cm  $\times$  3.9 cm  $\times$  7.5 cm in size with mild pleural effusion

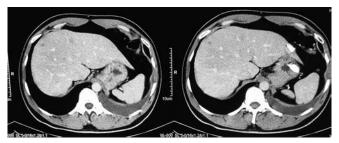

Figure 5: Multiple ill-defined poorly delineated space-occupying lesions involving all segments of liver

seen with all histopathologies of lung cancer. The primary tumor is usually detected before the patient becomes symptomatic with other symptoms, unlike this case. [6] In this case, the patient presented with a metastatic site, with an asymptomatic primary.

In case of gingival metastasis, clinical distinction becomes difficult between benign and malignant lesion.<sup>[7]</sup> A rapidly growing gingival mass has a broad differential diagnosis including odontogenic infection, cysts, pyogenic granuloma, and benign tumors. The patient will be symptomatic with local pain, swelling, difficulty in swallowing, and bleeding.<sup>[2]</sup> In case of rapid progression of symptoms along with ulceration and discharge, malignancy should be high on the cards.<sup>[8]</sup>

Pathogenesis of oral metastasis is unclear, but thought to be a multistage process in which cells detach themselves from the primary tumor and transported by lymphatic or blood vessels. In oral soft tissues, chronically inflamed mucosa, especially gingiva, has a rich capillary network, which can trap the malignant cells and cause metastasis.<sup>[8]</sup> The primary tumor causing metastases to oral cavity is variable depending on the pattern of colonization in the oral cavity. Lung cancer in males and breast cancer in females remain leading causes.<sup>[4]</sup>

The challenge with oral metastasis is late presentation of the primary tumor with multiple sites of metastasis. Hence, prognosis remains dismal. They are treated with systemic chemotherapy and palliative radiotherapy. The average overall survival of metastatic lung cancer is between 4 and 5 months and 1 year, with maximum survival noted for 5 years.<sup>[9]</sup>

#### CONCLUSION

Oral soft-tissue metastasis in a case of lung cancer is uncommon. Moreover, in this case, the patient presented with an oral swelling which led to the diagnosis of his primary lung cancer. Detailed clinical examination and a thorough histopathological correlation hold the key to diagnosis and management of these patients.

#### **Declaration of patient consent**

The authors certify that they have obtained all appropriate patient consent forms. In the form the patient(s) has/have given his/her/their consent for his/her/their images and other clinical information to be reported in the journal. The patients understand that their names and initials will not be published and due efforts will be made to conceal their identity, but anonymity cannot be guaranteed.

## Financial support and sponsorship

Nil.

#### Conflicts of interest

There are no conflicts of interest.

#### **REFERENCES**

- Akheel M, Tomar SS, Hussain SM. Metastatic oral soft-tissue lesions: An incidental finding in four cases. South Asian J Cancer 2013;2:146.
- Rajappa S, Loya AC, Rao DR, Rao IS, Surath A, Srihari U. Metastasis to oral cavity – A report of two cases and review of literature. Indian J Med Paediatr Oncol 2005;26:43-6.
- Misir AF, Mercan U, Günhan O. Metastasis of lung adenocarcinoma to the mandible: Report of a case. J Oral Maxillofac Pathol 2013;17:253-6.
- Hirshberg A, Shnaiderman-Shapiro A, Kaplan I, Berger R. Metastatic tumours to the oral cavity – Pathogenesis and analysis of 673 cases. Oral Oncol 2008;44:743-52.
- Seoane J, Van der Waal I, Van der Waal RI, Cameselle-Teijeiro J, Antón I, Tardio A, et al. Metastatic tumours to the oral cavity: A survival study with a special focus on gingival metastases. J Clin Periodontol 2009;36:488-92.
- van der Waal RI, Buter J, van der Waal I. Oral metastases: Report of 24 cases. Br J Oral Maxillofac Surg 2003;41:3-6.
- Paraskeva P, Chatzistamou I, Piperi E, Papadogeorgakis N, Sklavounou A. Metastatic lung adenocarcinoma to the mandibular gingiva Case report and review of the literature. Hellenic Archives of Oral & Maxillofacial Surgery. 2012;1:55–61.
- Curien R, Moizan H, Gerard E. Gingival metastasis of a bronchogenic adenocarcinoma: Report of a case. Oral Surg Oral Med Oral Pathol Oral Radiol Endod 2007;104:e25-8.
- 9. López-Jornet P, Garcia G, Camacho-Alonso F. Isolated gingival metastasis from lung carcinoma. N Y State Dent J 2011;77:27-8.