Address for correspondence Wilson Bizimana, MD, Department of

Radiology, UHC Ibn SINA, Rabat 8083, Morocco (e-mail: wilson.bizimana@gmail.com).



A Radiological Curiosity of a Rare Diagnosis: Lhermitte-Duclos Disease

Wilson Bizimana¹ Rita Oze Koudouhonon¹ Suzanne Rita Aubin Igombe¹ Waïs A. Amarkak¹ Khadija Benelhosni¹ Ittimade Nassar¹ Nabil Billah Moatassim¹

¹ Central Radiology Department, UHC Ibn SINA, Mohamed V. University, Rabat, Morocco

Asian J Oncol 2022;8:136-139.

Abstract

Keywords

disease

► cerebellum

► Lhermitte Duclos

tiger striping sign

Lhermitte–Duclos disease (LDD) is a rare cerebellar lesion, described in 1920 by two French physicians: Lhermitte and Duclos. The clinical presentation is usually made of neurological symptoms. This lesion is characterized by a hamartomatous lesion in the posterior fossa. Mainly diagnosed by MRI, when it comes to preoperative, the T2weightened MRI demonstrates the classical "tiger-striped" pattern. The definitive diagnosis, nonetheless, is histopathological. The treatment for LDD consists of surgical decompression or excision. We present here a rare case of a woman who developed neurological symptoms that led to LDD diagnosis to describe protocol MRI imaging, the main findings and their pathophysiological meanings.

Introduction

Lhermitte Duclos disease is a dysplastic gangliocytoma. The incidence is approximately 5 per million per year.¹ It is an extremely rare benign tumor of specific cerebellar localization, with poorly understood etiopathogeny.² It was first described in 1920 by two French people, Lhermitte and Duclos.³ There is a recognition of a higher female preponderance.⁴ Magnetic resonance imaging can identify its characteristic image due to a distortion of the laminar architecture of the cerebellum and impregnating a tiger striped and flaky appearance to the lesion area of the cerebellum. The treatment is a simple monitoring if the patient is asymptomatic or decompression excision surgery when the patient is hyper symptomatic.

Patient and Observation

We present a 30-year-old women patient who is admitted for headache and sometimes vomiting .Faced with this meningeal syndrome, a brain CT scan was done in 2019 noting a heterogeneous hypodensity of the left cerebellar hemisphere without any signs of subarachnoid hemorrhage. A Brain MRI done in August 2020 showed the presence on the left cerebellar hemisphere, an alternation of roughly parallel linear bands in net hypo-signal T1, high signal T2, T2 flair and diffusion with non-enhancement after injection of Gadovist .The lesion produced a mass effect on the vermis, the fourth ventricle, and on the punt and it measured $59 \times 60 \times 68$ mm. The MRI did not note any abnormality in the supratentorial stage or hydrocephaly or other malformation of the posterior cerebral fossa. The conduct performed consisted of a craniotomy for a biopsy performed in the Neurosurgery department and finally the anatomopathologist concluded a dysplastic gangliocytoma of the cerebellum. One year later, i.e., in July 2021, the same symptomatology associated with visual disturbances reappeared. Imaging control was requested from the same central radiology department and the following sequences were performed,

DOI https://doi.org/ 10.1055/s-0042-1748638. ISSN 2454-6798. © 2022. Spring Hope Cancer Foundation & Young Oncologist Group of Asia. All rights reserved.

This is an open access article published by Thieme under the terms of the Creative Commons Attribution-NonDerivative-NonCommercial-License, permitting copying and reproduction so long as the original work is given appropriate credit. Contents may not be used for commercial purposes, or adapted, remixed, transformed or built upon. (https://creativecommons.org/licenses/by-nc-nd/4.0/)

Thieme Medical and Scientific Publishers Pvt. Ltd., A-12, 2nd Floor, Sector 2, Noida-201301 UP, India

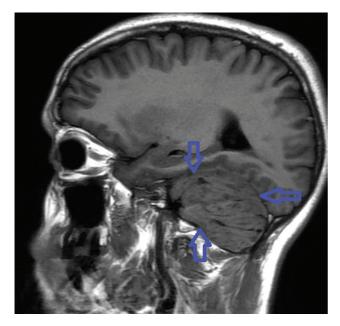

Fig. 1 Left mass cerebellum in T1-weighted sequence MRI.

T1 sequence, T2 flair sequence, sequence of diffusion, echo of gradient (T2*), T1FS + gadolinium. MRI found at the level of the left cerebellar hemisphere, a mass of striated, lamellar appearance formed by the alternation of linear bands roughly parallel in net hypo-intensity T1 (**-Fig. 1**), hyperintense T2, and flair (**-Fig. 2**)with weak restriction of the diffusion in some zones (**-Fig. 3**) and presenting a weak venous enhancement draining into the left lateral sinus (**-Fig. 4**). This time, it was measuring $71 \times 77 \times 50 \text{ mm}$ (AP × T × H). Laterally, this process exerted a mass effect on the vermis, the fourth ventricle and the punt with no hydrocephalus upstream (**-Fig. 2** and **4**). The comparison with the anterior exam concluded that dysplastic gangliocytoma of the left

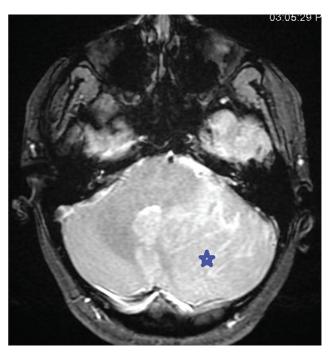

Fig. 3 Hyperintensity intralesional on diffusion sequence MRI.

cerebellum was relatively stable. In view of clinical imaging, the patient was referred to Neurosurgery Department and scheduled for RCP to discuss symptomatic treatment with monitoring or outright surgery excision of the mass.

Discussion

Lhermitte-Duclos disease, or dysplastic cerebellar gangliocytoma, is a rare hamartomatous lesion due to abnormal development and unilateral hemispheric expansion of the

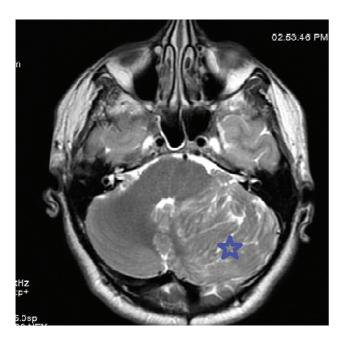

Fig. 2 Hyperintensity intralesional on T2 sequence MRI showing the typical striated or tiger-striped folia pattern.

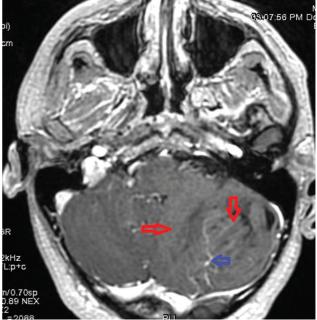

Fig. 4 Absence of enhancement intralesional with venous abnormalities on T1 + Gado sequence MRI.

cerebellum.⁵ Dysplastic cerebellar gangliocytoma is seen in adult and children, most frequently in young adults in the thirties.⁶ Clinically, patients may be asymptomatic, or they may present with symptoms and signs of increased intracranial pressure. Cranial nerve palsies, cerebellar symptoms, gait ataxia, and sudden neurological deterioration as a result of occlusive hydrocephalus are frequent findings.^{6,7}

Imaging Findings

On a CT examination, dysplastic cerebellar gangliocytoma presents as a low-density cerebellar mass, which may contain calcification and does not show enhancement.⁸ MRI is the best imaging performed to diagnose Lhermitte-Duclos disease (LDD). The MRI protocol is standard: axial, sagittal, and coronal planes are required. The most common sequences are T1, T2, Flair, DWI (b1000), the Injection of Gadolinium and spectroscopy at 135m/s, MRI checks for architectural disorganization and cortical hyper-trophy, and loss of parallelism of the cerebellar lamellae or folia.³

The characteristic of tiger striped and flaky appearance is found in T2 FSE and T2 Flair in the form of leafy and tabby mass syndrome of the cerebellar hemisphere. The involvement is often unilateral, very rarely bilateral, only one case reported in literature.⁹ In T1-weighted image, there is distortion of foliar architecture of cerebellum in isointense or hypointense compared with gray substance (**-Figs. 1** and **5**). T2 Flair, T2weighted axial, and coronal imaging revealed a well-circumscribed hyperintense mass with lamellar areas of isointensity which occurs as a result of enlargement of cerebellar folia and compressed sulci (**-Fig. 2**). After injection of gadolinium (T1FS + Gado), two figures can be observed: either a hypervascularization compared with the healthy contralateral Spectroscopy sequence shows a non-specific drop in NAA with inverted lactate peak and reduction in choline. An absence of an increase in choline leading to a drop in the NAA/Cr and Cho/Cr ratio, reflects the absence of aggressiveness of a tumor in the majority of cases.^{12,14} Mass syndrome has a mass effect most often on the fourth ventricle and sometimes on the protuberance. This increase in the cerebellar mass ratio is related to an abundance of dilated intra- and perilesional veins, in the altered cell layers and along the leptomeninges. The abnormality is hemispheric and unilateral most often but only one case of bilaterality has been reported.^{9,15} In sum, the typical striated or tiger-striped folia pattern is a characteristic finding of LDD also named dysplastic gangliocytoma.¹⁶

The radiologist must be careful with the medulloblastoma which can mimic this diagnosis by rarely showing a resemblance of these morphological characteristics except that in the latter we observe a peak of choline on spectroscopy.^{13,14} From the above, histological proof is inescapable. Histological hallmarks of the disease are thickening and hypermyelination of the outer molecular layer, loss of Purkinje cells and white matter, dysplastic ganglion cells with rounded nuclei, and abundant mitochondria invading the inner granular layer.^{2,5}

Recurrences are possible in case of incomplete excision and a syndromic association with Cowden disease is frequently found involving LDD, multiple skin lesions, and cancers (breast, thyroid, digestive, and genitourinary). In this Cowden disease, LDD represents the neurological expression of this rare genetic disease.^{17,18}

Diagnosis criteria of Cowden Syndrome adapted from MESTER 2014¹⁸

Pathognomonic criteria	Major criteria	Minor criteria
Mucocutaneous lesions: - Facial trichilemmomas - Acral keratoses - Papillomatous papules - Mucosal lesions	Breast cancer Non-medullary thyroid cancer Macrocephaly Endometrial Cancer Lhermitte-Duclos disease	Benign thyroid lesions (goiter/nodules) Mental retardation Hamartomatous intestinal polyps Lipomas Fibrocystic breast disease Fibromas Genitourinary tumors or malformations
 b. Cutaneous facial papule c. Oral mucosal papilloma d. Six or more palmoplant 	eous lesions alone if: es, at least three of which are biopsy-confirr s plus oral mucosal papillomatosis, or cosis plus acral keratoses, or	ned trichilemmomas, or

parenchyma, a situation which is very rare, in connection with venous abnormalities of development and not an angiogenesis or an absence of contrast enhancement which proves that post-gadolinium-enhanced axial T1-weighted image demonstrates no significant enhancement within the mass testifying to the integrity of the blood-brain barrier (**Fig. 4**).^{10,11} In diffusion it is identified by a global hyperintensity of the lesional zone with an alternation of the zones in restriction of diffusion and absence of restriction of diffusion confirmed by the ADC cartography(**Fig. 3**). Diffusion properties in LDD can be variable depending on the contributions from the inner layer and the thick outer molecular layer with large dysplastic neurons.¹² This testifies to hypercellularity and the high intralesional axonal concentration.¹³ According to literature, in few cases, LDD could be associated with other malformation of the posterior fossa like Chiari malformation.⁴ Association with other lesions such as macrocephaly, polydactylies, multiple hemangioma, goiter, intestinal polyps was often observed.¹⁹ Diagnostic considerations or differential included glioma, subacute infarct, vascular malformation with cerebellar venous congestion, rhombencephalosynapsis, cerebellar dysplasia, medulloblastoma or, less likely, cerebellitis^{8,10}

Current modes of treatment described in the literature consisted of medical (medications or radiotherapy) or surgical treatment, comprising of VP shunt or biopsy and lesion debulking^{4,20}

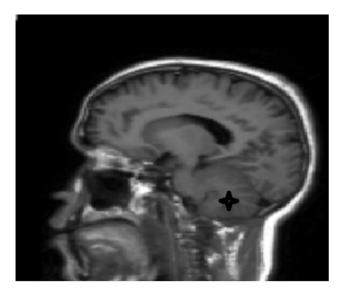

Fig. 5 Right cerebellum hemisphere normal in T1-weighted sequence MRI.

Conclusion

LDD is a radiological curiosity due to its rarity, presentation, and location. The striped T2-weighted appearance of the cerebellum referred to as" tiger striping sign" gives it a typical characteristic recognizable by any radiologist proven for his diagnosis. The MRI features of LDD are almost unique and can be considered for diagnosis. The treatment can be either surgical or not. However, the definitive treatment of LDD is a surgical resection with decompression of the posterior fossa by total or subtotal tumor removal. Nowadays, Lhermitte– Duclos disease is regarded as a benign, treatable, and even curable condition.

Authors' Contributions

W.B. contributed toward writing the manuscript and organizing images and corresponding author's submission. R.O.K.G. contributed to radiological image search and proofreading of the manuscript. S.R.A.I. and W.A.A. contributed toward proofreading and approval of the manuscript. K.B. reviewed and approved the manuscript. N.B.M. did the conception of input, manuscript reviewing, and final approval of the manuscript. I.N. supervised and approved the final manuscript.

Conflict of Interest None declared.

Acknowledgments

The authors thank Billah Nabil Moatassim and Ittimade Nassar for their contribution and advice to succeed in this work.

References

- 1 Walke V, Bijwe S, D' Costa G, et al. Lhermitte–Duclos disease in a young adult: rare entity. Iran J Pathol 2013;8(03):194–198
- 2 Uygur S, Coelho de Andrade M, Almeida Ito Brum CD, et al. Lhermitte-Duclos disease images in neurology Arq. Neuro-Psiquiatr 2014;72(05):392–393
- 3 Otheman Y, Aalouane R, Aarab C, Rammouz I. A case report of Lhermitte-Duclos disease revealed by psychiatric disturbances. Ann Gen Psychiatry 2017;16:24
- 4 Tuli S, Provias JP, Bernstein M. Lhermitte-Duclos disease: literature review and novel treatment strategy. Can J Neurol Sci 1997; 24(02):155–160
- 5 Biswas SN, Chakraborty PP, Patra S. Lhermitte-Duclos disease. BMJ Case Rep 2016;2016:bcr2015214235
- 6 Shinagare AB, Patil NK, Sorte SZ. Case 144: dysplastic cerebellar gangliocytoma (Lhermitte-Duclos disease). Radiology 2009;251 (01):298–303
- 7 Vieira de Rezende Pinto WB, Sgobbi de Souza PV. Brain MRI features in Lhermitte-Duclos disease. Images in neurology Arq. Neuro-Psiquiatr 2014;72(08):645
- 8 Amaya H, Salvador E, Patricia M. Lhermitte-Duclos Disease: Typical MRI Findings. Eurorad; 2018
- 9 Borni M, Kammoun B, Kolsi F, Abdelmouleh S, Boudawara MZ. The Lhermitte-Duclos disease: a rare bilateral cerebellar location of a rare pathology. Pan Afr Med J 2019;33:118
- 10 Rheinboldt M, Delproposto Z, Blase J, et al. Acute presentation of Lhermitte-Duclos disease in adult patient in association with Cowden syndrome. Appl Radiol 2016;45:28–31
- 11 Zhou L, Luo L, Hui X, You C, Yang Y, Xu J. Three adolescents with Lhermitte-Duclos disease. J Clin Neurosci 2009;16(01):124–127
- 12 Haris AA, Chandra SR, Peethambaran B. Lhermitte-Duclos disease. Neurol India 2008;56(04):495–496
- 13 Bayat MRH, Sarawan J. findings in Lhermitte-Duclos disease. J Radiol 2005;9(01):30–31
- 14 Moenninghoff C, Kraff O, Schlamann M, Ladd ME, Katsarava Z, Gizewski ER. Assessing a dysplastic cerebellar gangliocytoma (Lhermitte-Duclos disease) with 7T MR imaging. Korean J Radiol 2010;11(02):244–248
- 15 Smith RR, Grossman RI, Goldberg HI, Hackney DB, Bilaniuk LT, Zimmerman RA. MR imaging of Lhermitte-Duclos disease: a case report. AJNR Am J Neuroradiol 1989;10(01):187–189
- 16 Van Lieshout A, Gielens MP, Noordveld RB. Lhermitte-Duclos disease. JBR-BTR 2014;97(03):178–179
- 17 Dias Veloso V, Carvalho V, Rezende N, et al. Lhermitte-Duclos disease associated with Cowden syndrome: a case report of a rare genetic hamartomatous disorder. Neurology 2020;94:750
- 18 Khandpur U, Huntoon K, Smith-Cohn M, Shaw A, Elder JB. Bilateral recurrent dysplastic cerebellar gangliocytoma (Lhermitte-Duclos Disease) in Cowden syndrome: a case report and literature review. World Neurosurg 2019;127:319–325
- 19 Longy M. Lhermitte-Duclos disease. Atlas Genet Cytogenet Oncol Haematol 2002;6(01):58–58
- 20 Landeiro JA, Acioly MA. Lhermitte-Duclos disease. Images in neurology. Arq Neuropsquiatr 2014;72(05):392–393